What is the best diagnosis?

- A. Morphea
- B. Lichen sclerosus
- C. Cryptococcosis
- D. Subcutaneous T-cell lymphoma
- E. Paraffinoma

Paraffinoma

Pearls



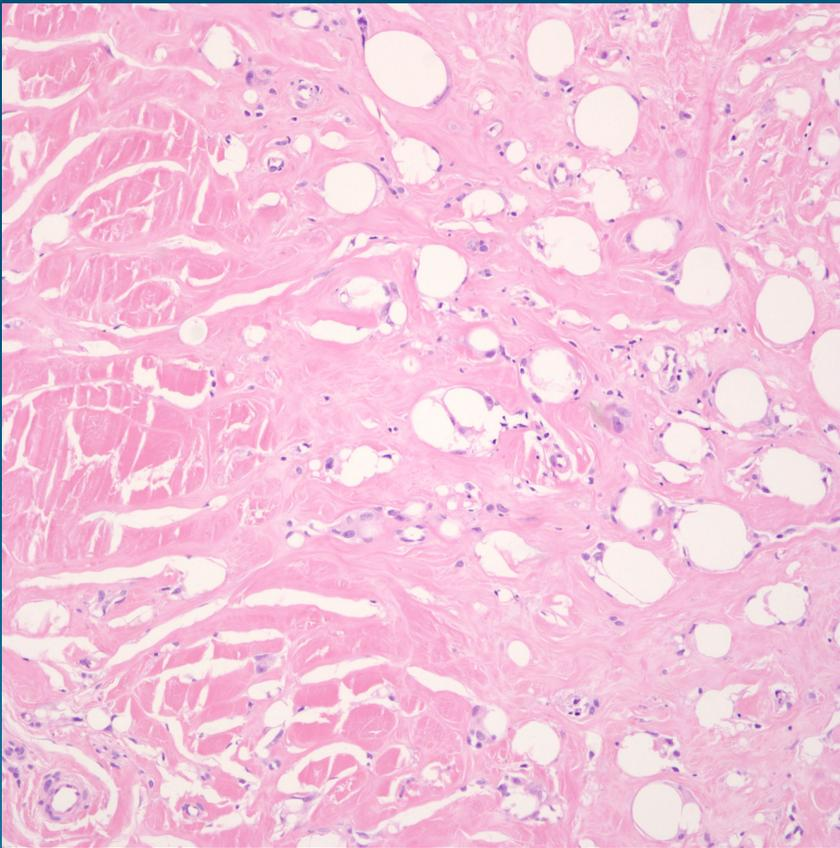

- Diffuse sclerosis with multiple pseudocystic spaces of varying size
- Polarization negative